

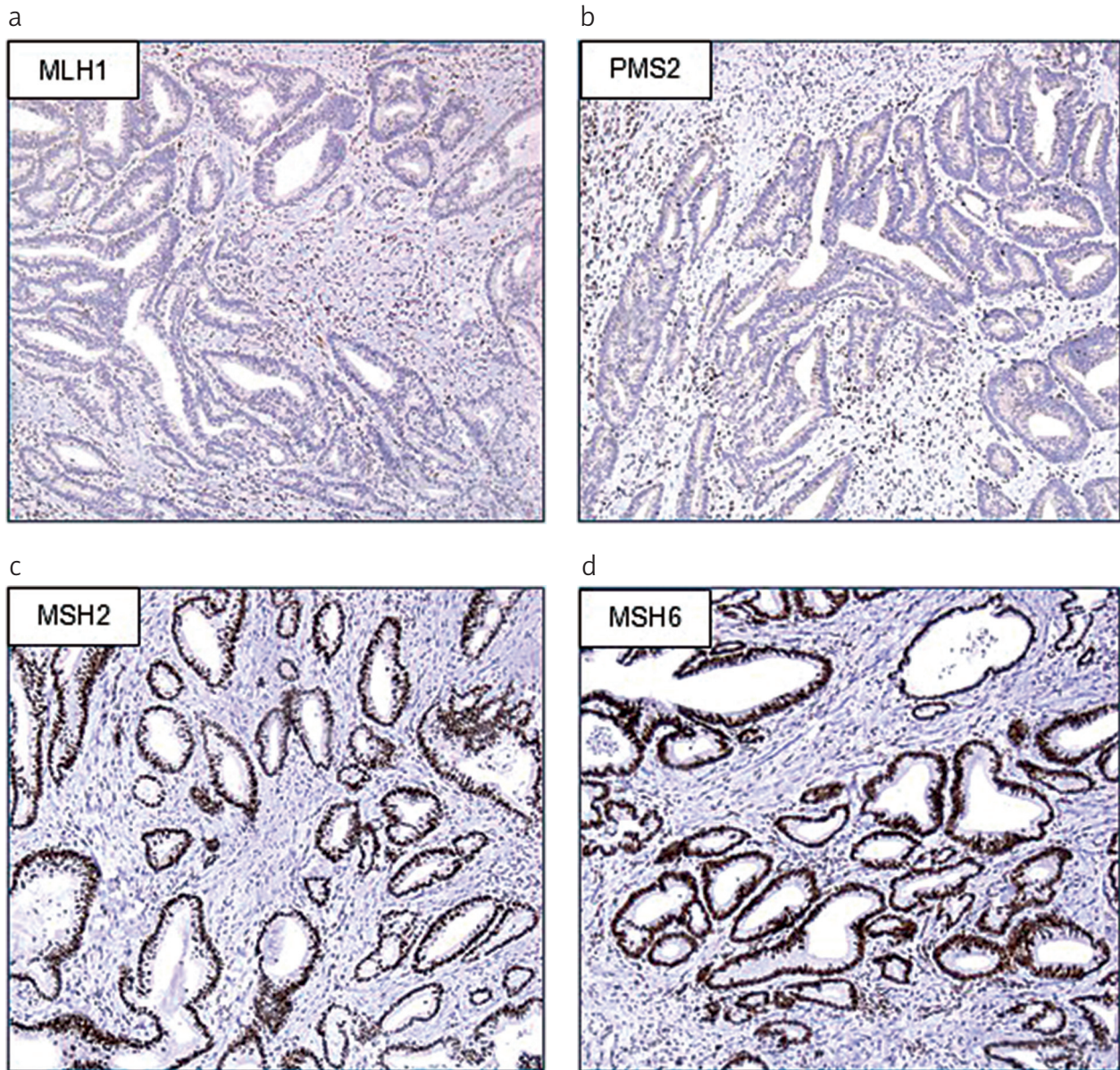


Figure S. Immunohistochemical Staining for Mismatch-Repair Proteins in Colorectal adenocarcinoma. Figure "a" and "b" show negative staining for MLH1 and PMS2 with internal controls (e.g., lymphocytes or stromal cells) remained positive. Figure "c" and "d" show nuclear positive staining for MSH2 and MSH6.